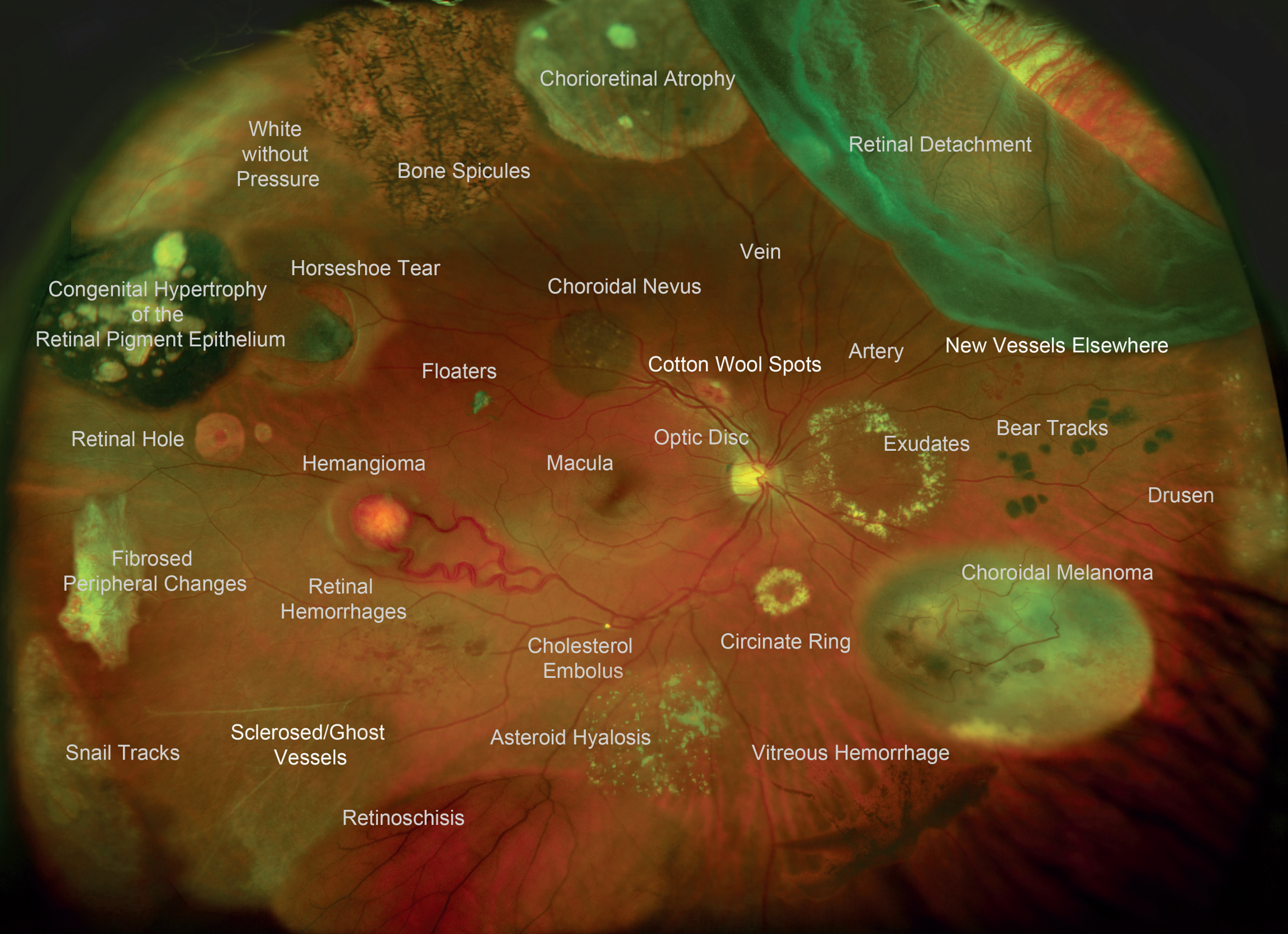




White
without
Pressure

Bone Spicules

Chorioretinal Atrophy

Retinal Detachment

Vein

Horseshoe Tear

Choroidal Nevus

Congenital Hypertrophy
of the
Retinal Pigment Epithelium

Artery

New Vessels Elsewhere

Cotton Wool Spots

Floater

Retinal Hole

Hemangioma

Macula

Optic Disc

Exudates

Bear Tracks

Drusen

Fibrosed
Peripheral Changes

Retinal
Hemorrhages

Cholesterol
Embolus

Circinate Ring

Choroidal Melanoma

Snail Tracks

Sclerosed/Ghost
Vessels

Asteroid Hyalosis

Vitreous Hemorrhage

Retinoschisis



optomap® color rg Diagnostic Atlas



Image independently verified. GA-00128 / 6
© 2025 Optos plc. All Rights Reserved.